

## Case report

### **A rare case of early infectious endocarditis after surgical patch closure of atrial septal defects revealed by acute limb ischemia**

#### **ABSTRACT**

We report the case of a 47 years-old female who She presented to the emergency department with acute pain and coldness in the left lower limb 5 months after surgical closure of atrial septal defects. Initial examination was consistent with a clinical presentation of acute limb ischemia. Doppler ultrasonography and Computed Tomography angiography of the lower extremity arteries confirmed the presence of an occlusion on the left leg tripod. Echocardiography assessment revealed the presence of two echogenic friable formations on both sides of the surgical atrial septal defect closing patch suggestive of vegetation. Blood tests showed elevated inflammation and infection markers as well as positive blood culture for staphylococcus aureus. The patient was treated by antibiotics for 6 weeks and underwent a surgical patch closure replacement.

#### **KEYWORDS**

Early infectious endocarditis, antibiotic prophylaxis, atrial septal defects, Surgical patch closure

#### **ABBREVIATIONS**

ASD: Atrial septal defect  
CHD: congenital heart disease  
CT: Computed Tomography  
CRP: C-reactive protein  
ESC: European society of cardiology  
PCT: Procalcitonin  
TEE: Transesophageal echocardiography  
TTE: Transthoracic echocardiography  
WBC: Wight blood cell count

#### **1. INTRODUCTION**

Infective endocarditis after atrial septal defect (ASD) surgical patch closure is extremely rare, We report an extremely rare case of early infective endocarditis that occurred in an 47-year-old female patient, 5 months after cardiac surgery.

#### **2. CASE PRESENTATION**

**Comment [rc1]:** Please re state the title  
Suggestion: Acute limb ischemia as a complication of an early infetious endocarditis after an atrial septal defect patch closure

**Comment [rc2]:** Abstract in case report should have the following  
1.Summary of case  
2.Problem it addresses  
3.implications

**Comment [rc3]:** check grammar

**Comment [rc4]:** Better specify what arteries are occluded

**Comment [rc5]:** Can you restate or use better term? friable would imply touching something to be determine friability.

**Comment [rc6]:** Restate sentence and check grammar and spelling

**Comment [rc7]:** Introduction :  
Should include a description and overview of the topic , related literature. This should establish the importance and uniqueness of the case

**Comment [rc8]:** Too short, please add more information and sources

**Comment [rc9]:** Should include  
1.patient demographics  
2.history of illness  
3.physical examination findings  
4.test results confirming diagnosis  
5.treatment plans

We report the case of a 47 years-old female who underwent a surgical closure of atrial septal defects with a patch on August 2012. She presented to the emergency department on January 2020 (5 months after cardiac surgery) with acute pain and coldness in her left lower limb. At initial physical examination, the patient had stable hemodynamic and respiratory state, her blood pressure was 100/60 mmHg, open air oxygen saturation was 98% and her temperature was 37.8°C. left lower limb physical examination was consistent with a clinical presentation of acute limb ischemia. Doppler ultrasonography and Computed Tomography (CT) angiography of the lower extremity arteries confirmed the presence of an occlusion on the left arterial leg tripod. The Electrocardiogram showed a regular sinus rhythm at 90 beats per minute, a fixed PR interval of 160 ms, with fine QRS, without repolarization disorders. Transthoracic echocardiography assessment revealed the presence of two echogenic friable formations with vibratory movement on both sides of the surgical atrial septal defect closing patch, measuring 13 x 9 mm on the right side and 14 x 13 mm on the left side, without patch dislocation nor interatrial shunts and without other valvular damages. Left ventricular systolic and diastolic function were normal and right ventricular systolic function was normal.

Blood tests showed elevated inflammation and infection markers including C-reactive protein (CRP) (up to 264 mg/L), Procalcitonin (PCT) (up to 3.2 ng/ml), high white blood cell count (WBC) (up to 20310 /mm<sup>3</sup>) as well as two positive blood cultures for staphylococcus aureus penicillin susceptible. Tomographic assessment including brain CT and bodyscan did not reveal a deep infectious location or any other embolic location.

The patient was treated by intravenous antibiotics for 6 weeks with Gentamicin (2 weeks, 3 mg/kg/day) and Triaxon (6 weeks, 2 g/day) and underwent a surgical patch closure replacement after 2 weeks of intravenous antibiotics. Dental care was performed.

**Comment [rc10]:** I am confused of the history.. is it 5 months or 8 years (2012-2020) ?

**Comment [rc11]:** Open air (outdoor ?) you mean room air ?

**Comment [rc12]:** Can you state the actual findings on examination. Mention the 5P's pain, pallor, pulselessness, paresthesia, poikilothermia

Not all readers will know what is the clinical manifestations of acute limb ischemia

**Comment [rc13]:** Mention what specific arteries.

**Comment [rc14]:** Please be objective in stating the ECG findings : PR interval is 018sec, QRS 0.08 sec etc to be more scientific

**Comment [rc15]:** Please restate, check grammar and spelling

**Comment [rc16]:** Please use generic name of the drug

**Comment [rc17]:** Are the findings in the dental care ? if there are please mention them here

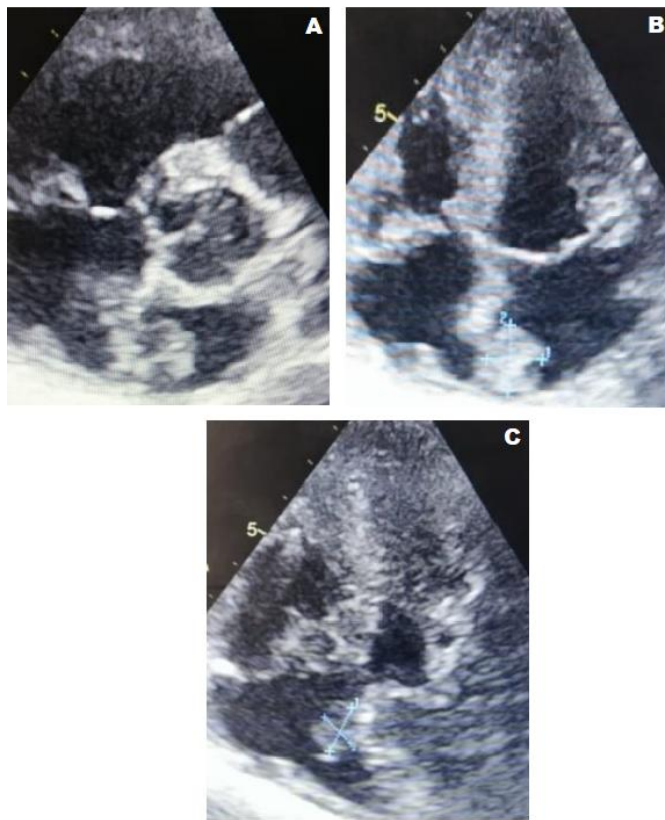

Figure 1: Transthoracic echocardiography (A) Basal parasternal short axis view (B) Apical 4 chamber view (C) Right ventricular apical view : showing two formations on both sides of the surgical atrial septal defect closing patch.

### 3. DISCUSSION

Infective endocarditis is commonly considered to be an exceptional event following percutaneous ASD device closure and it is very exceptional after surgical patch closure (2). Most reported cases in literature relates to endocarditis after percutaneous device closure of ASD. To our knowledge this is the second case of infective endocarditis of surgical patch of ASD and the first case reporting an early endocarditis on surgical patch of ASD.

Infective endocarditis after ASD correction can have various clinical presentations including persistent fever, impaired general condition, chest pain, systemic emboli, petechiae, and septic shock. Diagnosis is made by transesophageal echocardiography (TEE) and positive blood cultures in most cases, sometimes by transthoracic echocardiography (TTE). *Staphylococcus aureus* is found in most cases. Other reported germs are streptococcus, *Bacillus pumilus*, and *Klebsiella pneumonia*. Negative blood cultures can be observed (3). Management of infective endocarditis after ASD device consists of intravenous antibiotics for at least 6 weeks. Surgical removal of the device is usually necessary after 2-3 weeks of antibiotics in cases with systemic embolization, big size or growing vegetation, non-

**Comment [rc18]:** Can you put labels of the vegetations in the diagram to be precised in all the 3 echocardiographic views

**Comment [rc19]:** Germs ? you mean microorganisms ? please change

controlled infection, abscess, or in other case surgery must be performed urgently in complicated cases with cardiogenic shock or refractory heart failure. The search for an infectious entry point, in particular dental is essential.

Mechanisms of infection after ASD closure procedure are unclear (4). Screening for signs of infection before cardiac surgery is recommended and thus postponing ASD closure when the patient presents with any recent clinical symptoms of infection. In reported cases of infective endocarditis after ASD closure, some invasive procedures were performed shortly after ASD occlusion, suggesting bacteremia following the procedure. The risk for infective endocarditis might have therefore been underestimated (5). Some authors suggested that infection might have occurred before the end of neo-endothelialization, with seeding of microorganisms after the procedure, and development of thrombus and bacteremia (6),(7).

Reported cases of infective endocarditis might therefore challenge the duration of endocarditis prophylaxis after ASD closure. Recent guidelines on prevention, diagnosis, and treatment of infective endocarditis have restrained antibiotic prophylaxis and reinforced nonspecific hygiene measures, recommending good oral hygiene and regular dental care to reduce the risk of infection (3)(1) (8) . However, in a recent survey, more than half of the cardiologists do not follow the American Heart Association 2007 guidelines in their practice (9). The European society of cardiology (ESC) 2015 guidelines for the management of endocarditis kept the same antibiotic prophylaxis (10). Therefore, counseling for optimal oral health in patients at risk of infective endocarditis needs to be improved in current practice.

For congenital heart disease (CHD) patients, antibiotic prophylaxis before dental procedure is now recommended in five situations: prosthetic valve, previous infective endocarditis, unrepaired cyanotic CHD (including palliative shunts and conduits), completely repaired congenital heart defect with prosthetic material or device (whether placed using surgery or catheter intervention, during the first 6 months after the procedure), and repaired CHD with residual defects at the site or adjacent to the site of a prosthetic patch or prosthetic device (3),(1), (10).

#### 4. CONCLUSION

Infective endocarditis is considered to be an exceptional event following percutaneous ASD device closure. Specific infectious mechanisms remain unclear. Therefore, screening to recent infection before ASD closure is necessary. According to recent guidelines antibiotic prophylaxis is recommended only for 6 months after ASD closure if no residual shunt. Prevention of infection and good oral health on a long-term, or even life-long, basis following ASD device closure is mandatory.

**Comment [rc20]:** Should answer the objectives

#### 5. BIBLIOGRAPHY

1. Wilson W, Taubert KA, Gewitz M, Lockhart PB, Baddour LM, Levison M, et al. Prevention of infective endocarditis: guidelines from the American Heart Association: a guideline from the American Heart Association Rheumatic Fever, Endocarditis, and Kawasaki Disease Committee, Council on Cardiovascular Disease in the Young, and the Council on Clinical Cardiology, Council on Cardiovascular Surgery and

Anesthesia, and the Quality of Care and Outcomes Research Interdisciplinary Working Group. *Circulation*. 9 oct 2007;116(15):1736-54.

2. Honnorat E, Seng P, Riberi A, Habib G, Stein A. Late infectious endocarditis of surgical patch closure of atrial septal defects diagnosed by 18F-fluorodeoxyglucose gated cardiac computed tomography (18F-FDG-PET/CT): a case report. *BMC Res Notes*. 24 août 2016;9(1):416.
3. Amedro P, Soulatges C, Fraisse A. Infective endocarditis after device closure of atrial septal defects: Case report and review of the literature. *Catheter Cardiovasc Interv*. 2017;89(2):324-34.
4. Goldstein JA, Beardslee MA, Xu H, Sundt TM, Lasala JM. Infective endocarditis resulting from CardioSEAL closure of a patent foramen ovale. *Catheter Cardiovasc Interv Off J Soc Card Angiogr Interv*. févr 2002;55(2):217-20; discussion 221.
5. Bullock AM, Menahem S, Wilkinson JL. Infective endocarditis on an occluder closing an atrial septal defect. *Cardiol Young*. janv 1999;9(1):65-7.
6. Sievert H, Babic UU, Hausdorf G, Schneider M, Höpp HW, Pfeiffer D, et al. Transcatheter closure of atrial septal defect and patent foramen ovale with ASDOS device (a multi-institutional European trial). *Am J Cardiol*. 1 déc 1998;82(11):1405-13.
7. Lock JE, Rome JJ, Davis R, Van Praagh S, Perry SB, Van Praagh R, et al. Transcatheter closure of atrial septal defects. Experimental studies. *Circulation*. mai 1989;79(5):1091-9.
8. Baltimore RS, Gewitz M, Baddour LM, Beerman LB, Jackson MA, Lockhart PB, et al. Infective Endocarditis in Childhood: 2015 Update: A Scientific Statement From the American Heart Association. *Circulation*. 13 oct 2015;132(15):1487-515.
9. Naik RJ, Patel NR, Wang M, Shah NC. Infective endocarditis prophylaxis: current practice trend among paediatric cardiologists: are we following the 2007 guidelines? *Cardiol Young*. août 2016;26(6):1176-82.
10. Habib G, Lancellotti P, Antunes MJ, Bongiorni MG, Casalta J-P, Del Zotti F, et al. 2015 ESC Guidelines for the management of infective endocarditis: The Task Force for the Management of Infective Endocarditis of the European Society of Cardiology (ESC). Endorsed by: European Association for Cardio-Thoracic Surgery (EACTS), the European Association of Nuclear Medicine (EANM). *Eur Heart J*. 21 nov 2015;36(44):3075-128.