

Recurrent intestinal obstruction in a teenager with a classic case of Peutz-Jeghers syndrome: a case report

Abstract

Introduction: Peutz-Jeghers syndrome (PJS) is a rare autosomal dominant inherited disorder with incomplete penetrance characterised by gastrointestinal (GI) hamartomatous polyps and mucocutaneous pigmentation that includes the lips and gums. Intestinal lesions may be evident from bleeding but more commonly arise from painful intestinal cramps associated with obstruction due to recurrent intussusception. The gastrointestinal hamartomatous polyps in PJS is associated with a significantly increased risk of malignant transformation.

Case Presentation: We reported the case of a 13-year-old African descent boy who presented with colicky abdominal pain and passage of mucoid non-bloody stool. Pigmentation of the buccal mucosa was noted, and abdominal examination reveals a painful distressed child, distended abdomen, and generalised tenderness. Urgent abdominal ultrasound scan (USS) showed dilated bowel loops with increased peristalsis suggestive of intestinal obstruction. Laparotomy was undertaken and adhesiolysis and polypectomy were done. Histology of the polyp revealed malignant epithelial tumour consistent with adenocarcinoma.

Conclusion: Intestinal obstruction in patient with PJS may indicate a surgical emergency like intussusception, which, if not promptly diagnosed, and managed appropriately can result in bowel ischaemia with consequent long segment bowel gangrene and short bowel syndrome even if it is successfully managed.

Keywords: Adenocarcinoma, Mucocutaneous, Peutz-Jeghers, Recurrent, Teenager.

INTRODUCTION

Peutz-Jeghers syndrome (PJS) is a rare, autosomal dominant inherited gastrointestinal (GI) hamartomatous polyposis syndrome with incomplete penetrance.¹ The syndrome is characterized by mucocutaneous pigmentation that includes the lips and gums and hamartomas of the GI tract, with an incidence of 1 in 30,000 to 120,000 live births.² Deeply

pigmented discrete freckles are occasionally seen at birth or during infancy on the lips, buccal mucosa, and even around the mouth. Intestinal lesions may be evident from bleeding but more commonly arise from painful intestinal cramps associated with obstruction due to recurrent intussusception. Peutz-Jeghers syndrome is also associated with gastrointestinal and extra gastrointestinal hamartomatous polyps with a significantly increased risk of malignant transformation.³ The relative risk of mortality from a gastrointestinal malignancy is 13 times higher. The risk of any other cancer, especially in the testes and ovary, pancreas, breast, and lungs, is nine times higher than in the general population.^{4,5} Most patients have a characteristic clinical course of recurrent episodes of polyp induced bowel obstruction and bleeding from intussusception. Therefore, the syndrome has no gender preference and affects males and females equally.

Giardiello *et al.* proposed criteria for diagnosing this rare syndrome, requiring histological confirmation of hamartomatous gastrointestinal (GI) polyps and two of the following features: small bowel polyposis, positive family history of PJS and distinctive features of characteristics pigmented skin or mucosal brown macules.⁴

CASE PRESENTATION

A 13-year-old boy of African descent was apparently well until three months prior to presentation when he started passing loose stool 5-6 episodes per day, small volume, mucoid, non-bloody. It was associated with vomiting at the same time of about 1-2 episodes per day, large volume bilious, non-projectile, not blood-stained, containing recently ingested feed.

There was associated colicky abdominal pain (mostly periumbilical) lasting for about 10-30 minutes, non-radiating, with no known relieving or aggravating factors. The pain was severe enough to make the patient cry, with no associated abdominal distention and no yellowish discolouration of the eyes. The patient had had a similar episode three years ago and was managed as an intestinal obstruction secondary to intussusception. The patient is not known to have sickle cell anaemia or diabetes. There was no family history of similar presentation or malignancy. At the onset of his illness, he was taken to a Non-Governmental Organisation (NGO) facility. He was admitted for nine days and treated with IV medications that the mother was unsure of. He was then discharged a week before presentation following improvement in abdominal pain. Abdominal pain reoccurred four days before his presentation, prompting his presentation to our Emergency Paediatric Unit (EPU).

On examination, the child was in painful distress; oral cavity examination showed oral mucosal macular hyperpigmentation (Figure 1). The abdomen was slightly distended and moved with respiration, and there was a supra-umbilical surgical scar with a generalized tenderness preventing further examination. However, bowel sound was hypoactive. Digital rectal examination revealed good perianal hygiene, normal sphincteric tone, the rectum was filled with faeces and examining gloved finger was stained with well-formed stool. There was no mass felt in the rectum.

The patient was initially evaluated and managed as a case of acute abdomen secondary to intestinal obstruction secondary to adhesion. He had surgery done four years ago for intestinal obstruction secondary to intussusception.

Abdomino-pelvic ultrasound scan showed dilated bowel loops with increased peristalsis, given impression and features suggestive of intestinal obstruction. No feature suggestive of intussusception was seen.

A plain abdominal X-ray showed dilated bowel loops with bowel gas. No multiple air-fluid levels were seen.

The patient was placed on nil per Os (NPO), IV ceftriaxone at 100mg/kg/day, IV Metronidazole at 7.5mg/kg/dose 8 hourly, and a nasogastric tube passed for gastric decompression.

The patient was then reviewed by the Paediatric Surgery team on admission and assessed to have sub-acute intestinal obstruction secondary to intestinal adhesion. An initial line of management was maintained with the observation of the patient.

The patient was managed conservatively for six days and was noted to have not passed stool for the period of admission with progressive abdominal distension.

On the 7th day of admission, the patient had an exploratory laparotomy. Adhesiolysis and polypectomy were done. Intraoperative findings were dilated duodenum of about 20cm from the ligament of Treitz, intramural duodenal polyp with a long peduncle, and adhesion of omentum to the anterior abdominal wall. The polypoid sample was sent for histology, and the report revealed polypoid tissue measuring 5x3x2.5 cm surface appearing grey.

Microscopy revealed intestinal tissue with a malignant epithelial neoplasm composed of irregular glands invading the muscle coat and lined by columnar cells that are pleomorphic

and have hyper-chromatic to vesicular nuclei with prominent nucleoli and moderate cytoplasm. They are nuclear stratified in most areas and have few mitotic figures, consistent with adenocarcinoma with a tumour margin of 4mm (Figure 2).

Diagnosis of Adenocarcinoma was confirmed.

The family was counselled for further risk of extra-intestinal malignancies and the need for continuous surveillance

The patient was discharged one week after surgery as the pain subsided and he opened the bowel. He was discharged on oral Cefuroxime 250mg twice daily for five days, per oral Metronidazole 200mg thrice daily for five days, tabs ascorbic acid 200mg thrice daily for one week, and per oral dihydrocodeine 30mg thrice daily for five days.

The patient was commenced on adjuvant chemotherapy and completed six cycles consisting of:

IV Vincristine 1.5mg day 1, 8 and 15. IV Actinomycin D 1.5mg day 1. IV

Cyclophosphamide 500mg day 1. Per oral Allopurinol 100mg thrice daily to prevent tumour lysis syndrome. Per oral Proguanil 100mg daily prophylaxis against malaria, and oral Cotrimoxazole 24mg/kg body weight alternate days for prophylaxis against Pneumocystis carinii pneumonia.

Our patient is currently doing well with no relapse, at one year of completion of chemotherapy and back to school.

DISCUSSION

The first published report of Peutz-Jeghers with gastrointestinal familial polyposis and pigmentations was by Peutz in 1921, and later in 1949, documented that there are increased risk and association of these with malignancy.^{6,7} Peutz-Jeghers syndrome is a rare familial disorder with an incidence of 1 in 30-120,000 live birth.² It is inherited in an autosomal dominant fashion with incomplete penetrance.¹ There is also about 25% of sporadic transmission. Two independent research groups identified the mutated gene responsible for developing PJS.^{8,9} The gene was localized to chromosome 19p34-p36, also known as STK11, a serine-threonine kinase involved in regulating growth control. Even though not all patients with PJS have a mutation in this gene, mutations of chromosomes 6q and 19p have also been implicated as an underlying abnormality in the aetiology of PJS in a few families.¹⁰ In this

index case, the diagnosis was confirmed because of the hamartomatous small bowel polyps that led to lead point of intussusceptions and subsequent recurrent intestinal obstructions as well as the mucocutaneous hyperpigmentation similar to the case reported by Santosh *et al.*¹¹ We did not find a family history of PJS in the present case suggesting the possibility of a sporadic new mutation.

Complications that hamartomatous small intestinal polyps may induce include colicky abdominal pain and bowel obstruction due to intussusception, which is found recurrently in this case. Intestinal bleeding may also be seen; however, our patient did not have bleeding, which is at variance with the report of Bhattacharya report.¹² This patient is prone to many other extra-intestinal tumours like pancreatic adenocarcinoma, adenoma malignum, papilloma in bladder and pelvis, testicular Sertoli cell tumours, cholangioma, and papilloma with squamous metaplasia.¹³

In symptomatic polyps or a significant size larger than 1.5cm in diameter, a laparotomy with enteroscopy is recommended.¹¹ It has been widely argued whether the reduction of intussusception should precede bowel resection. Reduction of large bowel intussusceptions runs the risk of bowel perforation and peritoneal cavity contamination with faeces or more devastating tumour cells, mainly when the lead point is a tumour that is more commonly found in large bowel than small bowel intussusception. For this reason, en bloc resection is advocated with large bowel intussusception, whereas a reduction in small bowel intussusception should precede resection.^{14,15} Our patient had intussusception that was entirely small bowel and was successfully managed through surgical laparotomy, the first with bowel resection four years earlier. However, he escaped developing short bowel syndrome. Santosh *et al.* recommended intraoperative endoscopy and endoscopic polypectomy rather than segmental resection of the bowel to avoid consequent development of short bowel syndrome. Periodic endoscopic screening is also advocated every two years.¹⁶ The mouth to anus (M2A) capsule endoscopy has become the most useful screening tool.

CONCLUSIONS

We conclude that intestinal obstruction in a case of PJS may indicate a surgical emergency like intussusception, which, if not promptly diagnosed and appropriately managed can result in devastating bowel ischaemia with consequent long segment bowel gangrene and short bowel syndrome even if it is successfully managed.

UNDER PEER REVIEW

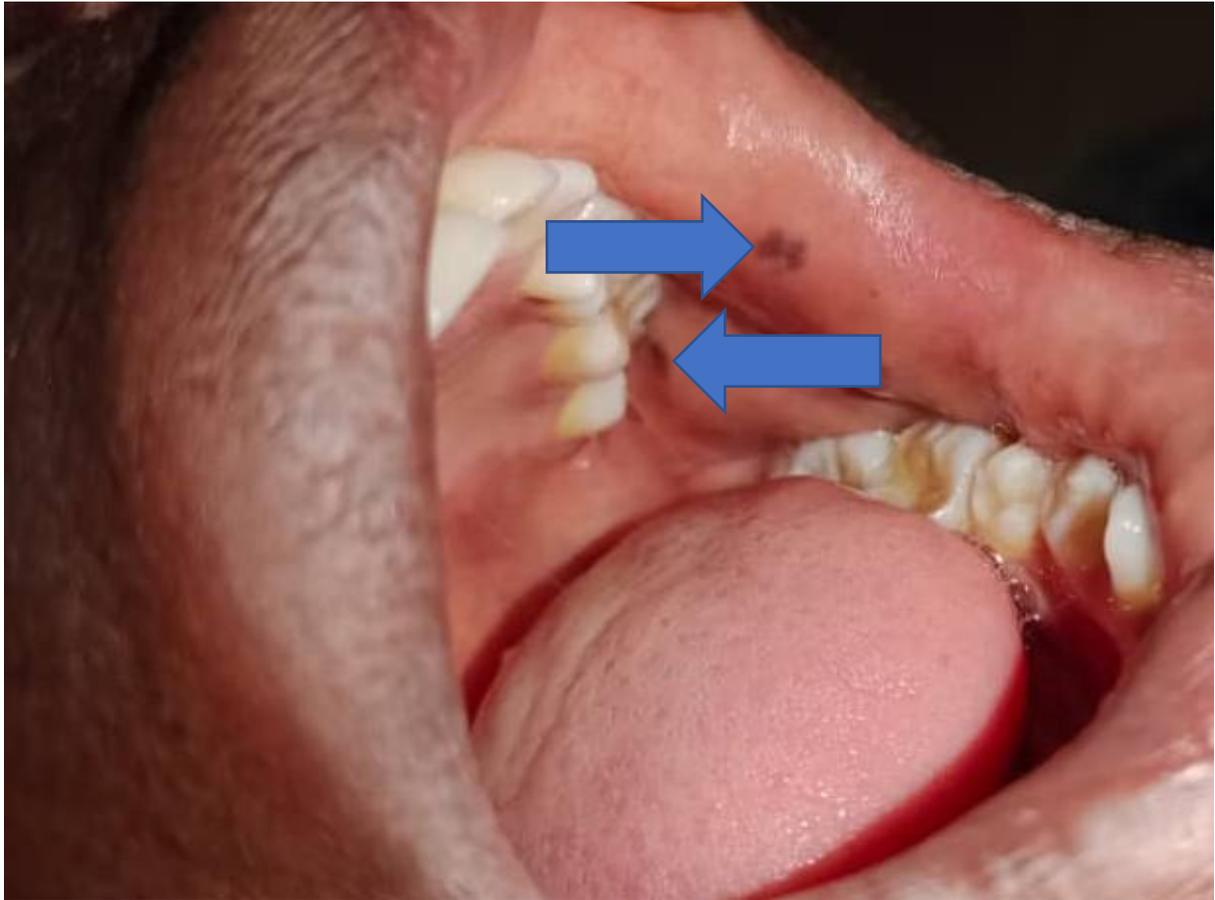

Figure 1: Oral cavity with hyperpigmented spots (blue arrows) at the left inner part of the cheek

UNDER PEP

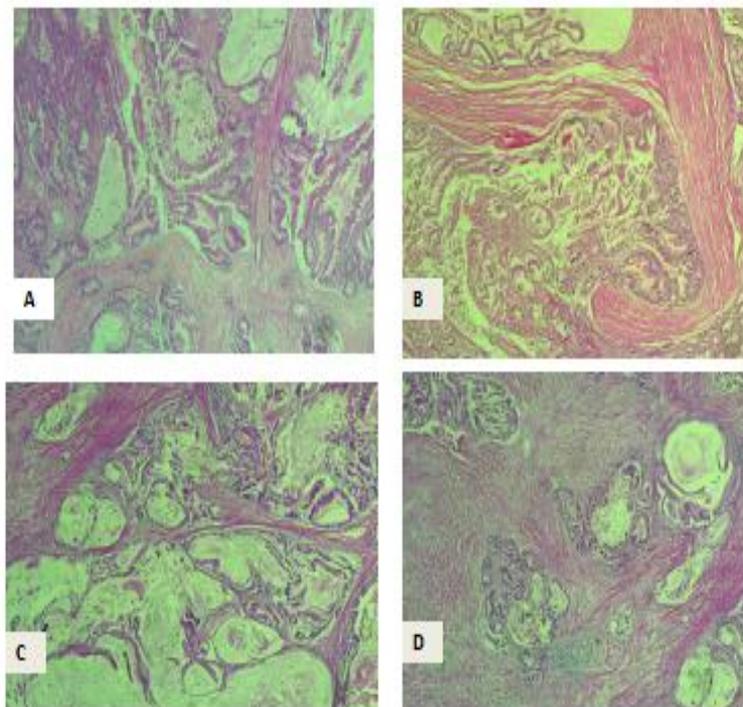

Figure 2: Photomicrographs:

A and B - Hamartomatous polyps with arborizing smooth muscle in the lamina propria.

C - Dilated glands exhibiting enteritis cystica profunda,

D - Dysplastic glands invading the muscle coat. (H and E X 100).

CONSENT

Written informed consent was obtained from the patient's caregiver (Biological father) and assent from the patient to publish this report and any accompanying images. A copy of the written consent is available for review by the journal's Editor-in-Chief.

REFERENCES

1. Cunningham JD, Vine AJ, Karch L, Aisenberg J: The role of laparoscopy in the management of intussusception in the Peutz-Jeghers syndrome: case report and review of the literature. *Surg Laparosc Endosc* 1998; 8(1):17-20.
2. Lindor NM, Green MH. The concise handbook of family cancer syndromes. Mayo familial Cancer Program. *J Natl Cancer Inst* 1998; 90(14): 1039-1041.
3. Santosh T, Patro MK, Nayak J, Behera B. A classical case of Peutz-Jeghers syndrome with brief review of literature. *Human Pathology: case reports* 2016; 4: 9-12.
4. Giardiello FM, Welsh SB, Hamilton SR, Offerhaus GJ, Gittelsohn AM, Booker SV *et al.* Increased risk of cancer in the Peutz-Jeghers syndrome. *N Engl J Med* 1987; 316(24): 1511-1514.
5. Spigelman AD, Murday V, Phillips RK. Cancer and the Peutz-Jeghers syndrome. *Gut* 1989; 30(11): 1588-90.
6. Peutz JL. On a very remarkable case of familial polyposis of the mucous membrane of the intestinal tract and nasopharynx accompanied by peculiar pigmentation of the skin and mucous membrane. *Ned Tijdschr Geneesk* 1921; 10: 134-46.
7. Swati BP, Biren JP, Hitesh AP, *et al.* Peutz-Jeghers syndrome. *Gujarat Med J* 2013; 68(2): 106-8.
8. Jenne DE, Reimann H, Nezu J, Friedal W, Loff S, Jeschke R, *et al.* Peutz-Jeghers syndrome is caused by mutations in a novel serine threonine. *Nat Genet* 1998; 18(1): 38-43.
9. Hemminki A, Markie D, Tomlinson I, Avizienyte E, Roth S, *et al.* A serine-threonine kinase gene defective in Peutz-Jeghers syndrome. *Nature* 1998; 391(6663): 184-7.
10. Hemminki A, Tomlinson I, Markie D, Jarvinen H, Sistonen P, *et al.* Localization of a susceptibility locus for Peutz-Jeghers syndrome to 19p using comparative genomic hybridization and targeted linkage analysis. *Nat Genet* 1997; 15(1): 87-90.
11. Santosh T, Patro MK, Nayak J, Behera B. A classical case of Peutz-Jeghers syndrome with brief review of literature. *Human Pathology Case Report* 2016; 4: 9-12.
12. Bhattacharya S, Mahapatra SR, Nangalia R, Palit A, Morrissey JR, Ruban E, Jadhav V, Mathew G. Melaena with Peutz-Jeghers syndrome: a case report. *Journal of medical case reports* 2010; 4: 44 <http://www.jmedicalcasereports.com/content/4/1/44>
13. Cecilia M, Fenoglio-Preiser. Peutz-Jeghers syndrome. *Gastrointestinal pathology: an atlas and text*. 3rd ed. Philadelphia: Lippincott Williams and Wilkin: 2008; 704-11.

14. Nagomey DM, Sarr MG, McIlrath DC. Surgical management of intussusception in the adult. *Ann Surg* 1981; 193(2): 230-6.
15. Barussaud M, Regenet N, Briennon X, de Kerviler B, Pessaux P, Kohneh-Sharhi N, Lehur PA, leborgne J, le Neel JC, Miralle E. Clinical spectrum and surgical approach of adult intussusceptions: a multicentric study. *Int J Colorectal Dis* 2006; 21(8): 834-9.
16. Hinds R, Philp C, Hyer W, Fell JM. Complications of childhood Peutz-Jeghers syndrome implications for pediatric screening. *J Pediatr Gastroenterol Nutr* 2004; 39(2): 219-20.

UNDER PEER REVIEW