

Anterior Thigh Myxofibrosarcoma with Management of Wide Excision and Modified Anterior Thigh Compartment Resection : A Case Report

ABSTRACT

Introduction: Myxofibrosarcoma (MFS) is a type of malignancy from the group of malignant fibrous histiocytoma. Myxofibrosarcoma is a type of soft tissue neoplasm that is aggressive. The clinical symptoms are not pathognomonic and the histological picture is very heterogeneous, often receiving delayed treatment and causing misdiagnosis. Complementary histochemical and immunohistochemical staining is mandatory to confirm the diagnosis of MFS. Extensive surgical treatment and followed by radiotherapy is the first choice of myxofibrosarcoma treatment.

Case Presentation: A 54-years old woman complained of a lump on her left thigh that had been getting bigger for the past 2 years. The lump initially looked the size of a marble, then grew to the size of a tennis ball in the last 7 months. On physical examination, a mass was found in the left thigh area, a hard, fixed mass, the size of a tennis ball. Fine needle aspiration examination showed suspicious results for myxofibrosarcoma. The patient underwent a Magnetic Resonance Imaging examination in the left lower extremity area and underwent wide excision and anterior thigh compartment resection surgery.

Discussion: Wide resection is the standard treatment for MFS.⁴ The choice of procedure for each patient is different and should be based on tumor size, location, stage, surrounding neurovascular and bony elements, as well as functional and cosmetic considerations.⁴ The minimum resection margin in MFS is at least 1 cm which aims to minimize the risk of local recurrence.⁴ The recommended resection margin is at least 2 cm for MFS resection.⁴ We had plan a 2 cm margin of the entire preoperative MRI enhancement area. It should be noted that the local recurrence rate for MFS in margin-negative resections is relatively high compared with other STS subtypes.

Conclusion: We recommend Wide Excision and Modified Anterior Thigh compartment Resectionis recommended procedure for anterior thigh

myxofibrosarcoma. This procedure involves preserving uncontaminated thigh neurovascular, and only resecting one of the sarcoma-infiltrated muscle heads and preserving the other quadriceps muscle head of the thigh to maintain knee extension function. This paper is the first report on the successful treatment of anterior thigh myxofibrosarcoma without weakness of knee extension complication.

Keywords: thigh myxofibrosarcoma, wide excision, modified anterior thigh compartment resection

INTRODUCTION

Myxofibrosarcoma (MFS) is a type of malignancy from the group of malignant fibrous histiocytoma. Myxofibrosarcoma is a type of soft tissue neoplasm that is aggressive.¹ The clinical symptoms are not pathognomonic and the histological picture is very heterogeneous, often receiving delayed treatment and causing misdiagnosis.¹ Complementary histochemical and immunohistochemical staining is mandatory to confirm the diagnosis of MFS.¹ Extensive surgical treatment and followed by radiotherapy is the first choice of myxofibrosarcoma treatment.¹

CASE PRESENTATION

A 54-years old woman complained of a lump on her left thigh that had been getting bigger for the past 2 years. The lump initially looked the size of a marble, then grew to the size of a tennis ball in the last 7 months. Physical examination revealed a mass in the right anterior thigh region, solid, fixed, multiple masses of varying size. The patient's vital signs showed blood pressure 137/93 mmHg, heart rate 96 beats/minute, respiration rate 20 breaths/minute, temperature 36.0°C. The patient's body mass index was in the underweight category (22,48 kg/m², weight: 56 kg; TB: 158 cm). On examination of the thorax and abdomen, there were no abnormalities.



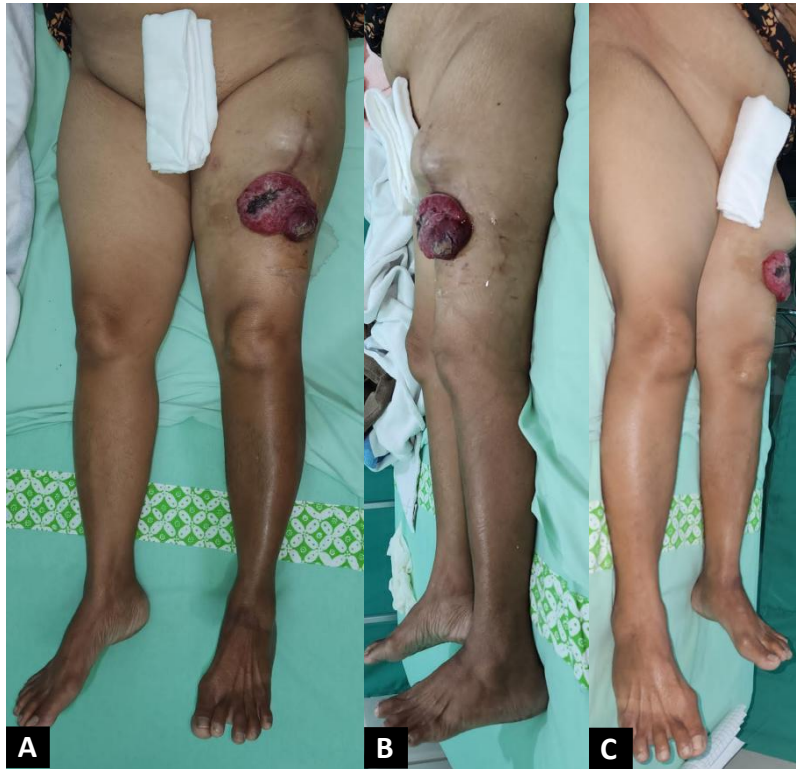

Fig. 1. Preoperative clinical picture (A, B and C)

The patient has a history of fine needle aspiration biopsy and immunohistochemistry examination with the results of myxofibrosarcoma was carried out in July 2023. The Extremity MRI with contrast in September 2023 showed a semisolid mass that infiltrates the rectus femoris muscle and part of the vastus lateralis muscle and the deep femoral artery. The size of the mass was 17 x 7.4 x 6.8 cm. Appearances were consistent with a myxofibrosarcoma.

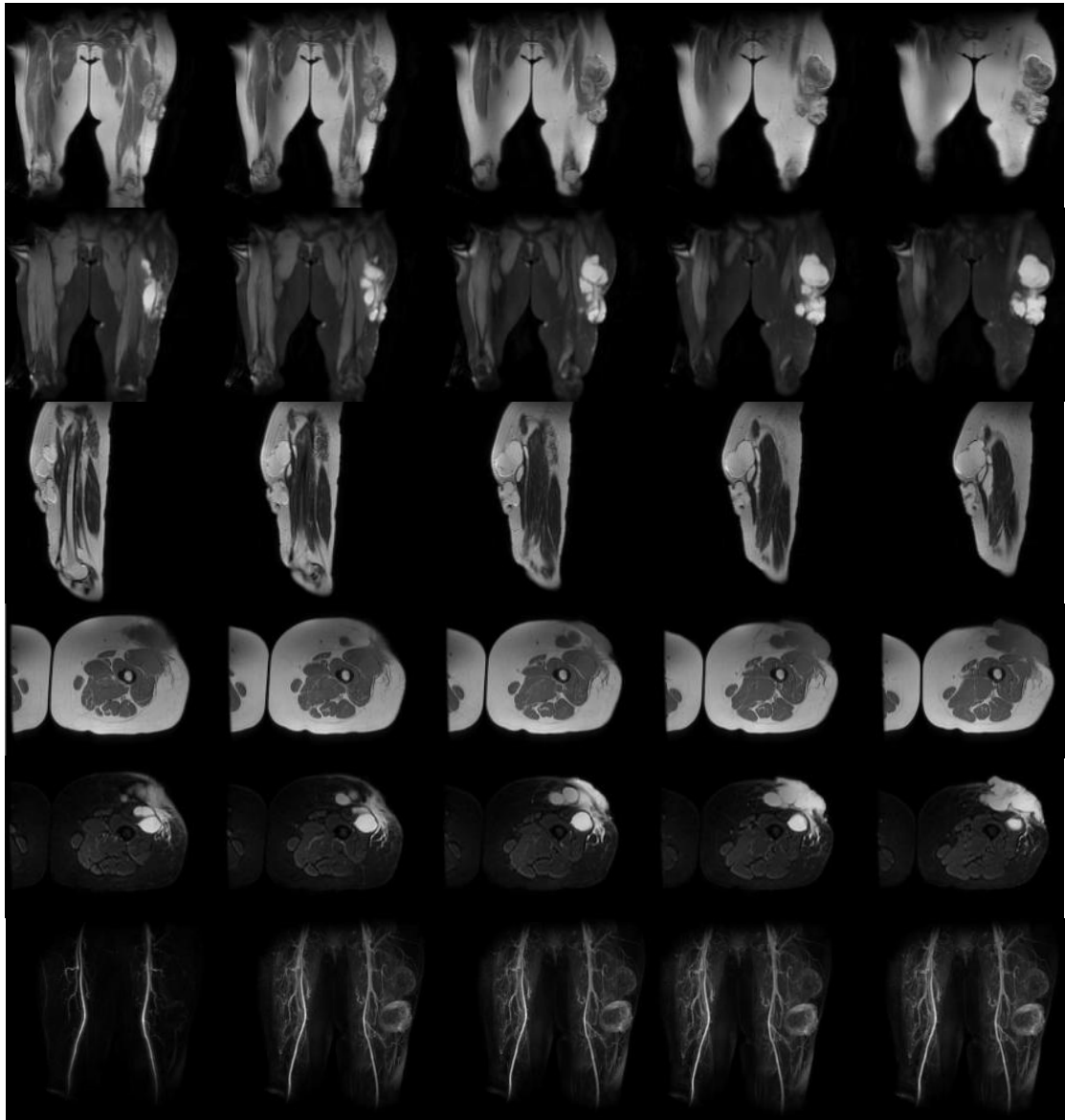

Fig. 2. Extremity MRI with contrast

Hematologic assessment in September 2023 showed that hemoglobin concentration was 10.9 g/L; mean cell volume was 31 fL, low white blood cell counts (9.6 g/L); platelet counts (584 g/L). Biochemical assessment based on Urea 27 mmol/L, Creatinin 1.6 μ mol/L). The management was treated Wide Excision and Modified Anterior Thigh compartment Resection.

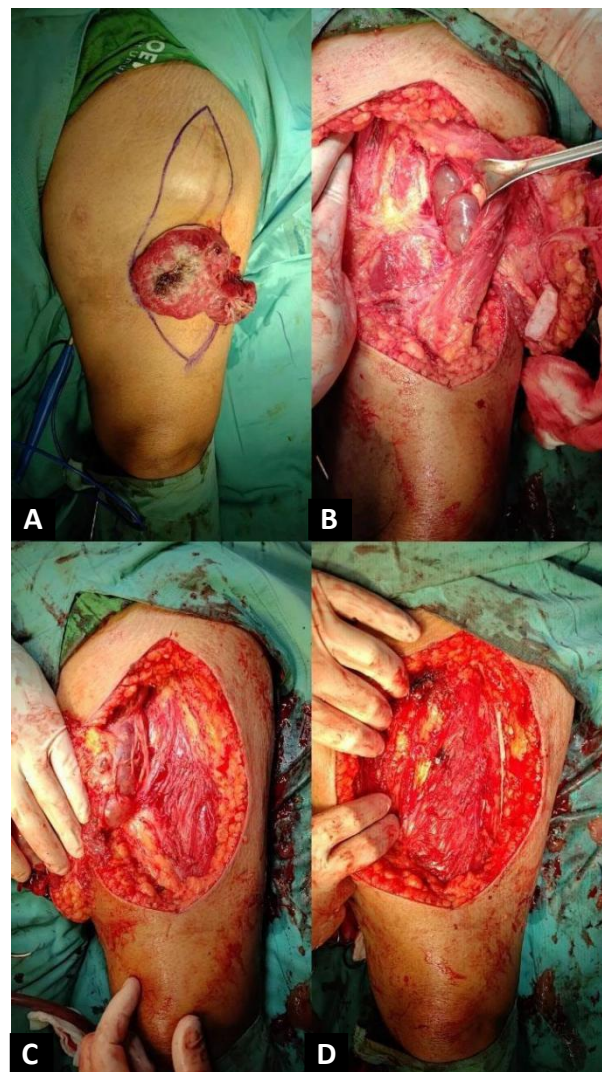

Fig. 3. Intraoperative : Desain Incision of tumor with 2 cm margin (A); Wide excision (B); preserving neurovascular and head of vastus medial muscle, vastus lateral muscle, intermedius muscle (C); anterior thigh compartment with rectus femoris muscle resection (D)

After wide excision and anterior thigh compartment resection procedure, the patient received painkiller ketorolac 30 mg injection / 8 hours and antibiotic ampicillin sulbactam 1.5 gr injection / 8 hours .The patient was recovered well for a day in treatment ward. After the patient in good condition, the patient was outward and advised to control the oncology surgery policlinic for evaluation.

DISCUSSION

For soft tissue sarcomas of the anterior thigh, resection of the entire anterior compartment is often performed. This results in the patient being unable to extend the knee.³ To avoid this, we can preserve one of the heads of the quadriceps, usually the broadus medialis muscle, with intact innervation, and thus the extension function of

the knee joint can be significantly preserved, while the requirements for radical oncological procedures are met.³ Modified anterior compartment resection is a resection procedure that preserves one or more quadriceps heads and requires thorough knowledge of the course and distribution of the femoral nerve branches from the level of the inguinal ligament to its termination at each quadriceps femoral head.³

Wide resection is the standard treatment for MFS.⁴ The choice of procedure for each patient is different and should be based on tumor size, location, stage, surrounding neurovascular and bony elements, as well as functional and cosmetic considerations.⁴ Deep intramuscular masses often require combined reconstruction including muscle flaps and skin grafts. Resection with R0 margins is more challenging for MFS due to its infiltrative growth nature.⁴ Adequate margins must take into account the width of the resection margin (quantity) and the type of anatomical obstruction (quality).⁴ The minimum resection margin in MFS is at least 1 cm which aims to minimize the risk of local recurrence.⁴ The recommended resection margin is at least 2 cm for MFS resection.⁴ We had plan a 2 cm margin of the entire preoperative MRI enhancement area. It should be noted that the local recurrence rate for MFS in margin-negative resections is relatively high compared with other STS subtypes.⁴ In addition, it should be considered that epithelioid subtype is an unfavorable prognostic factor for local recurrence.⁴

CONCLUSION

We recommend Wide Excision and Modified Anterior Thigh compartment Resectionis recommended procedure for anterior thigh myxofibrosarcoma. This procedure involves preserving the thigh neurovascular, and only resecting one of the sarcoma-infiltrated muscle heads and preserving the other quadriceps muscle head of the thigh to maintain knee extension function. This paper is the first report on the successful treatment of anterior thigh myxofibrosarcoma without weakness of knee extension complication.

Ethical Approval:

As per international standards or university standards written ethical approval has been collected and preserved by the author(s).

Consent

As per international standards or university standards, patient(s) written consent has been collected and preserved by the author(s).

REFERENCES

1. Charlotte Castronovo et al. Myxofibrosarcoma: A Diagnostic Pitfall. Rare Tumors. 2013 Apr 15; 5(2): 60–61.
2. Juan Enrique Berner, Timothy P. Crowley et al. The importance of clear margins in myxofibrosarcoma: Improving local control by means of staged resection and reconstruction. European Journal of Surgical Oncology Volume 47, Issue 10, October 2021, Pages 2627-2632
3. Mahmoud N Kulaylat , Constantine P Karakousis. Modified anterior compartment resection of the thigh. Int Surg. 2007 Sep-Oct;92(5):266-71
4. Jun Nishio, Shizuhide Nakayama. Biology and Management of High-Grade Myxofibrosarcoma: State of the Art and Future Perspectives. Diagnostics 2023, 13(19), 3022
5. Baheti AD, Sree Harsha Tirumani, Rosenthal MH, et al. Myxoid Soft-Tissue Neoplasms: Comprehensive Update of the Taxonomy and MRI Features. American Journal of Roentgenology. 2015;204(2):374-385. doi:<https://doi.org/10.2214/ajr.14.12888>
6. I. Rachdi, Daoud F, Fatma Khanchel, et al. Myxofibrosarcoma of the leg: A diagnostic challenge. Clinical Case Reports. 2020;8(12):3332-3335. doi:<https://doi.org/10.1002/ccr3.3414>
7. Rhee I, Benedetta Spazzoli, Stevens J, et al. Oncologic outcomes in myxofibrosarcomas: the role of a multidisciplinary approach and surgical resection margins. ANZ Journal of Surgery. 2023;93(3):577-584. doi:<https://doi.org/10.1111/ans.18320>
8. Radtke C, Panzica M, Khaled Dastagir, Krettek C, Vogt PM. Soft Tissue Coverage of the Lower Limb following Oncological Surgery. Frontiers in Oncology. 2016;5. doi:<https://doi.org/10.3389/fonc.2015.00303>
9. Endo M, Lin PP. Surgical margins in the management of extremity soft tissue sarcoma. Chinese clinical oncology. 2018;7(4):37-37. doi:<https://doi.org/10.21037/cco.2018.08.10>
10. Alexandre Rochwerger, Jean Camille Mattei. Management of soft tissue tumors of the musculoskeletal system. Orthopaedics & Traumatology: Surgery & Research. 2018;104(1):S9-S17. doi:<https://doi.org/10.1016/j.otsr.2017.05.031>
11. Daniels C, Wei Lien Wang, Madewell JE, Wei W, Amini B. Pattern of Recurrence of Myxofibrosarcoma is not Associated with Pattern at Presentation or Rate of Delayed Diagnosis. Iranian Journal of Radiology. 2016;14(1). doi:<https://doi.org/10.5812/iranjradiol.32548>