

## Case study

### SclerodermatomyositisOverlap syndrome: a rare bullous presentation

#### Abstract:

Overlap syndrome is diagnosed when at least two classical connective tissue diseases are observed in one patient, which develops simultaneously or sequentially. (1,2) Sclerodermatomyositis(SDM) is one of the overlapping syndromes, defined by the association of dermatomyositis and scleroderma, which may be localized or systemic. (3) The American College of Rheumatology European League against Rheumatism (ACR-EULAR) classification criteria are used to establish the diagnosis of systemic sclerosis and dermatomyositis. (4)

Clinically, this syndrome is characterized by the association of myalgia or myositis, arthralgia, with the skin changes of scleroderma, as well as Raynaud's phenomenon, interstitial lung disease, calcinosis, masked facies, dysphagia or esophageal dysmotility4,and immunologically, the presence of specific Pm/Scl antibodies in over 50% of cases. (3,5)

Rare cases in the literature have described this association, but not in its bullous form, which is why we report here on a patient with bullous sclerodermatomyositis.

**Key words:** Sclerodermatomyositis, bullous.

Comment [sk1]: No references in abstract

Comment [sk2]:

#### Introduction:

Sclerodermatomyositis overlap syndrome refers to a rare autoimmune condition characterized by features of both scleroderma (systemic sclerosis) and dermatomyositis.(3) Scleroderma involves thickening and hardening of the skin and connective tissues, while dermatomyositis affects the skin and muscles, causing muscle weakness and skin rash. (6) Sclerodermatomyositis has rarely been reported in the literature, and cases of bullous presentation have not been described. We therefore present a case detailing this uncommon manifestation of sclerodermatomyositis.

Comment [sk3]: Write more in this section, youcantake help of this article and can cite..[1. Reddy H, Kashiv P, Kumar S, et al. (March 26, 2024) Overlap of Scleroderma and Class V Lupus Nephritis: A Rare AutoimmuneConfluence.Cureus 16(3): e56990. DOI 10.7759/cureus.56990 2. Agrawal A, Bhagawati J, Kumar S, et al. (February 28, 2024) Black Digits Matter: A MultispecialtyEnigma. Cureus 16(2): e55133. DOI10.7759/cureus.55133]

#### Case report:

The patientaged 48, with a 4-year history of Raynaud phenomenon, was admitted to the dermatology department because of the appearance of pruritic bullous skin lesions. These lesions are characterized by phases of flare-up and remission. In addition, the patient presented with significant weight loss and asthenia.

3. Bhagawati J, Patel M, Saboo K, et al. (December 31, 2022) Jaccoud'sArthropathy in a Case of Mixed Connective Tissue Disorder: An InterestingTale. Cureus 14(12): e33170. DOI 10.7759/cureus.33170

Clinical examination revealed a lilac-colored erythema on the eyelids, sparing the periphery of the lips and the nasolabial fold, and extensive, symmetrical, erythematous and purplish macules on the décolleté (V-shaped erythema), the posterior surface of the neck, the upper part of the shoulders and the roots of the MS (shawl sign), as well as erythematous +/- scaly macules arranged in bands along the extensor tendon sheaths and strengthening opposite the MCP and IPP joints (Gottron sign). Extensive poikilodermal plaques were also noted on the upper trunk, with two sclerotic plaques on the thighs. In addition, several post-bullous erosions were found on the back, upper and lower limbs. (Figure 2)

Neuromuscular examination revealed global and segmental muscle weakness, as well as muscle deficits in the shoulder girdle, with difficulty in combing hair and reaching elevated objects, and in the pelvic girdle, with difficulty getting out of bed and a positive stool sign. And the rest of the clinical examination was normal.

Capillaroscopic examination showed mega capillaries with filiform hemorrhage as well as capillary rarefaction and presence of deserted beach. (figure 2)

Laboratory examination revealed increased creatine kinase, aspartate aminotransferase, alanine aminotransferase, lactic dehydrogenase and aldolase, and immunological tests revealed positive anti-nuclear antibodies and PM-Scl antigen.

An electromyogram showed ascattered and multifocal myogenic abnormality of proximal muscularis with absence of motor and sensory nerve conduction abnormalities.

A skin biopsy showed hyperkeratosis, vacuolization of the basal keratinocytes, perivascular lymphocytic infiltrate, dermal fibrosis and subepidermal vesiculation.

Finally, the diagnosis of sclerodermatomyositis in its bullous form was retained.

The patient was treated with oral corticosteroids (1mg/kg/j) and methotrexate 15mg/week.



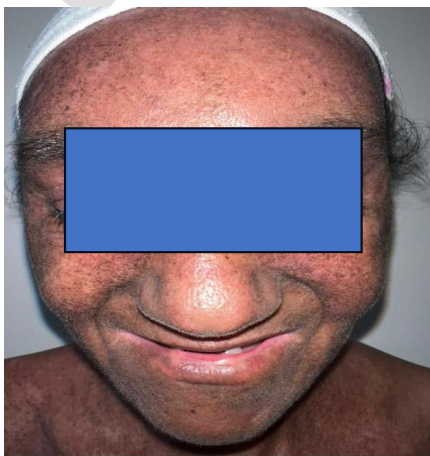

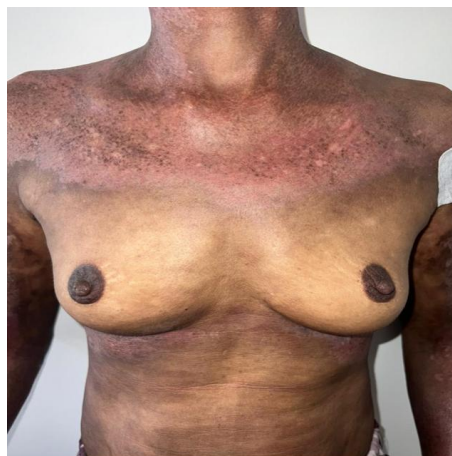

**A**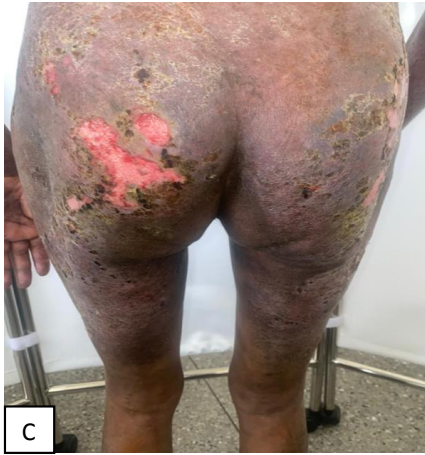 **B**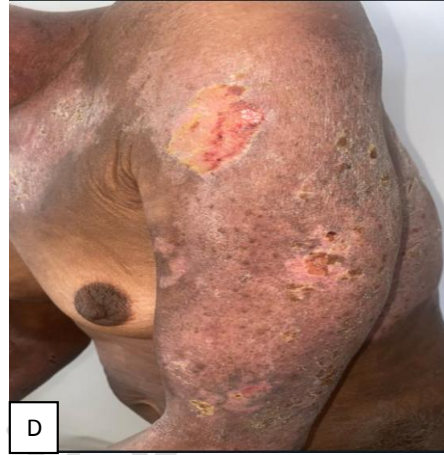 **C**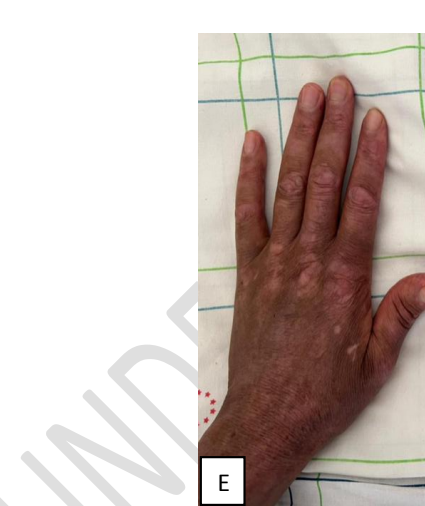 **D**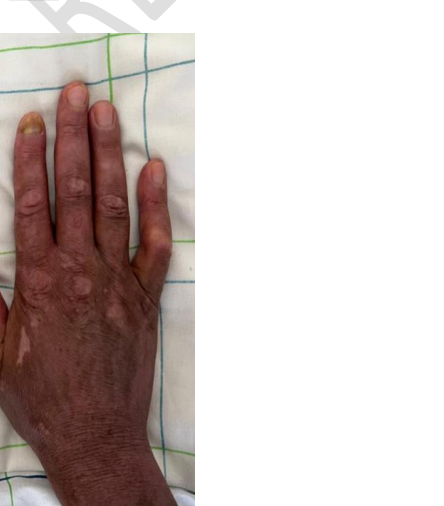 **E**

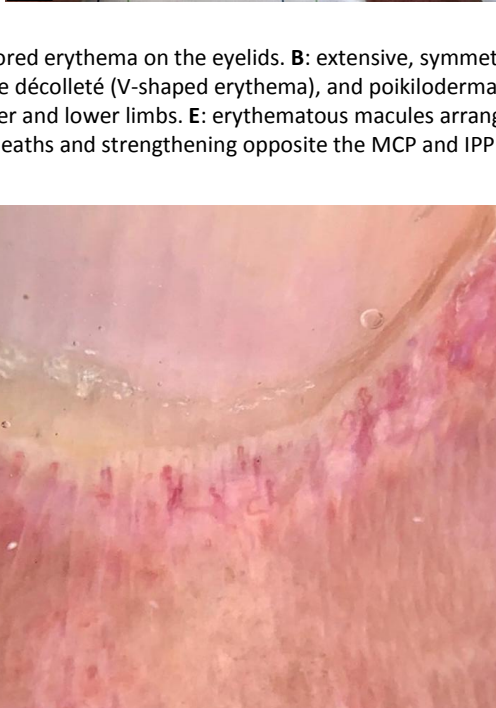

**Figure 1:** **A:** a lilac-colored erythema on the eyelids. **B:** extensive, symmetrical, erythematous and purplish macules on the décolleté (V-shaped erythema), and poikiloderma **C, D:** several post-bullous erosions on the upper and lower limbs. **E:** erythematous macules arranged in bands along the extensor tendon sheaths and strengthening opposite the MCP and IPP joints (Gottron sign).

**Figure 2:** Capillaroscopic showed megacapillaries, branched capillary with filiform hemorrhage as well as capillary rarefaction.

### Discussion:

Sclerodermatomyositis, a rare autoimmune disorder, presents a complex clinical picture due to the combination of symptoms of scleroderma (systemic sclerosis) and dermatomyositis. This is what we call overlap syndrome, its prevalence among autoimmune diseases is 25%. (5)

This condition poses diagnostic and therapeutic challenges, as it combines features of skin thickening and hardening characteristic of scleroderma with muscle weakness and skin rash typical of dermatomyositis. It usually affects adults, and it is rarely found in children. (7)

The pathogenesis of sclerodermatomyositis remains elusive, but it is believed to involve dysregulation of the immune system, leading to inflammation and tissue damage in both the skin and muscles. Genetic predisposition, environmental factors, and potential viral triggers have been implicated in the development of this condition, although further research is needed to elucidate the precise mechanisms. (8)

It clinically manifests with scleroderma-like skin changes, myalgia/myositis, Raynaud's phenomenon, dysphagia/esophageal hypomotility, interstitial lung disease (8-9). Skin lesions are often associated with itching or burning sensations, following exposure to sunlight or ultraviolet light. Other dermatomyositis-type skin lesions have been described but are rarely observed, such as bullae and post-bullous erosions, as described in our patient's case. (14) The presence of bullae or blisters, as seen in bullous sclerodermatomyositis, further complicates the clinical presentation and warrants careful evaluation

The bullous form of sclerodermatomyositis is often associated with a high incidence of malignant tumours. (10) In our patient, however, the extension work-up revealed no associated tumours, but clinicians need to be aware of and vigilant for bullous forms of MDS.

The association of the clinical signs of dermatomyositis with the signs of scleroderma suggests this diagnosis and the immunological and biological work-up should be completed with a skin and muscle biopsy to confirm the diagnosis.

In terms of biological diagnosis, an antibody directed against the PM-Scl antigen is often found. It is a principal biological marker of sclerodermatomyositis, found in over 50% of patients with this syndrome, but the positivity and persistence of this marker is independent of disease activity and progression. (3) The Positive ANA may be found in 50-80% of dermatomyositis cases, particularly in patients with overlap syndrome such as sclerodermatomyositis. (11,12) Electromyography (EMG) may still be useful for confirming myogenic changes. (13)

Possible differential diagnoses of sclerodermatomyositis include mixed connective tissue disease (MCTD) and Anti-Synthetase Syndrome (ASS). MCTD presents with combined features of Systemic Lupus Erythematosus (SLE), systemic sclerosis, Rheumatoid Arthritis (RA), dermatomyositis/ polymyositis, and a positive anti-U1-RNP antibody. (4)

Therapeutic management of MDS relies primarily on non-steroidal anti-inflammatory drugs or oral corticosteroids. However, in cases of severe disease, i.e. associated pulmonary or arthritic involvement, aggressive treatment (immunosuppressive therapy, intravenous immunoglobulins) and rigorous follow-up may be proposed. (8)

#### Reference:

- 1- Varga J. Disorders of immune-mediated injury: Systemic sclerosis (scleroderma) and related disorders. In: Jameson JL, Fauci AS, Kasper DL, *et al.* 20th edn. Harrison's principle of internal medicine. New York: McGraw-Hill, USA, 2546–2560 (2018).
- 2- Varga J. Clinical manifestations and diagnosis of systemic sclerosis (scleroderma) in adults. *Uptodate*. (2021).
- 3- Jablonska E, Chorzelski T, Blaszczyk M, Jarzabek-Chorzelska M, Kumar V, Beutner EH. Scleroderma/polymyositis overlap syndromes and their immunologic markers. *Clin Dermatol*.10(4):457-72 Review,1992. [PubMed](#)
- 4- ZenahbezuAbay, Nebiyu Bekele, *et al* Diagnosis of sclerodermatomyositis in Ethiopian woman, *International Journal of Clinical Rheumatology* (2021) Volume 16, Issue 7
- 5- Jury EC, D'Cruz D, Morrow WJ. Autoantibodies and overlap syndromes in autoimmune rheumatic disease. *J ClinPathol* 2001;54:340-7.
- 6- Iorizzo LJ, Jorizzo JL. The treatment and prognosis of dermatomyositis: an updated review. *J Am AcadDermatol* 2008;59:99-112.
- 7- Marcus M, Ilyas M, Tolaymat A. Childhood scleromyositis with a negative PM/Scl antibody. *Joint BoneSpine* 2010;77:73-5.
- 8- Febyani M, Purbo HD, Hamijoyo L *et al.* Sclerodermatomyositis. *Indon. J. Rheum.* 3, 32–36 (2011).

**Comment [sk4]:** Reference should be only after year 2010, so review your references.

- 9- Ambade GR, Dhurat RS, Lade N *et al.* Childhood sclerodermatomyositis with generalized morphea. *Indian. J. Dermatol. Venereol. Leprol.* 74(2), 148–150 (2008).
- 10- Kubo M, Sato S, Kitahara H, Tsuchida T, Tamaki K. Vesicle formation in dermatomyositis associated with gynecologic malignancies. *J Am Acad Dermatol* 1996; 34: 391-4. [\[PubMed\]](#)
- 11- James WD, Berger TG, Elston DM, editors. *Andrews' diseases of the skin clinical dermatology*. 10th ed. Canada: Elsevier; 2006. p. 166-77.
- 12- Nagaraju K, Lundberg IE. Inflammatory diseases of muscle and other myopathies. In: Firestein GS, Budd RC, Harris ED, McInnes IB, Ruddy S, Sargent JS, editors. *Kelley's textbook of rheumatology*. 8th ed. Philadelphia: Elsevier; 2009. p.1353-78.
- 13- Greenberg SA, Amato AA. Disorders of immune-mediated injury: Inflammatory myopathies. In: Jameson JL, Fauci AS, Kasper DL *et al.* 20<sup>th</sup> ed<sup>n</sup>. *Harrison's principle of internal medicine*. New York: McGraw-Hill, USA, 2590– 2596 (2018).
- 14- M Febyani,<sup>1</sup> H Purbo D,<sup>1</sup> L Hamijoyo,<sup>2</sup> E Sutedja,<sup>1</sup> O Suwarsa, Sclerodermatomyositis, *Indonesian Journal of Rheumatology* 2011;

Comment [sk5]: incomplete